This pocket card belongs to the SM diagnostic test pocket card series.

A Bone Marrow Examination Can Help You Uncover Systemic Mastocytosis

Bone marrow (BM) is the most common site of extracutaneous accumulation of mast cells in adult systemic mastocytosis (SM)^{1,2}



A BM examination is one of several tests that can be used for SM suspicion. Further workup involves assessing if the patient meets WHO criteria for SM diagnosis³

The presence of multifocal dense infiltrates of mast cells (≥15 mast cells in aggregates) represents the WHO major diagnostic criterion for SM³ BM examination is also important for WHO minor criteria:³

> Aberrant expression of CD25 and/or CD2 and/or CD30

These markers can be evaluated by serial sections, by immunohistochemistry or by flow cytometry¹

The presence of atypical (type I or type II) or spindle-shaped mast cells (>25%) These aberrant mast cell forms can be evaluated by a BM aspirate smear

DISCOVERSM

Blueprint Medicines and associated logos are trademarks of Blueprint Medicines Corporation. All rights reserved. (8) 2024 Blueprint Medicines (Netherlands) B.V. INTBP-PRXSM-24.005v1.0, 04/24

When to Perform a Bone Marrow Examination

ECNM recommends performing a BM examination in patients who exhibit clear signs of SM that trigger suspicion:²

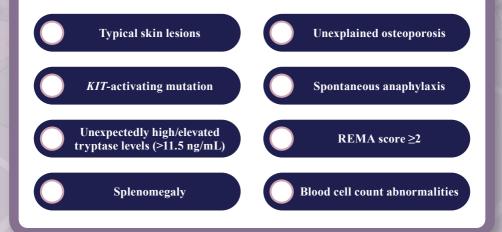

Ko

A BM examination is recommended to distinguish between adult cutaneous mastocytosis and SM when typical skin lesions are observed¹

For more information, visit: www.systemicmastocytosis-hcp.com

ECNM=European Competence Network on Mastocytosis; MCAS=mast cell activation syndrome; REMA=Red Española de Mastocitosis (Spanish Network on Mastocytosis); WHO=World Health Organization.

References: 1. Akin C. *Hematology Am Soc Hematol Educ Program.* 2022;2022(1):55–63. **2.** Valent P, *et al. J Allergy Clin Immunol Pract.* 2022;10(8):1999–2012.e6. **3.** Valent P, *et al. Hemasphere.* 2021;5(11):e646.